



HCG Curie-Abdur Razzaque Ansari Cancer Institute

(A Unit of Health Care Global Enterprises Ltd.)

HCG™ The Specialist
in Cancer Care
adding life to years

Ref No: - MS/EST/6064/20-21

Date: 04.08.20

ESTIMATE CERTIFICATE

This is to certify that Ms. **PRINCY KHALKHO** 08 Y/F, **D/O PRADEEP BHAGAT**, of VILL -TIGRA, P.O. - KAKARIA, P.S.- LAPUNG, BERO, RANCHI, Jharkhand and Hosp.No – 19707 /20 is under treatment of **Dr. Kumar Saurabh (Consultant Medical Oncologist)**. She has been diagnosed to have **Osteosarcoma** for which she requires Chemotherapy, Surgery, Supportive care and Investigations & Others. The approximate estimate for his above treatment is as follows:-

SL. NO	TREATMENT PLAN & INVESTIGATION	HOSPITAL RATE
1	Room charges expected X 30 DAYS	30000
2	Doctors Charges	10000
3	<u>Chemotherapy</u> Doxorubicin (zydus) Rs. 7166.27 Cisplatin (Natco) Rs 364.80 Methotrexate 9gm (Biochem) Rs 585/ 500 mg 500mg x 18 = Rs 10530.00 (for 9 mg) Peg filgrastim 6mg (Roche) Rs 7721.00 7166.27+364.80+10530+7721= 25782 x 6 = 154692.00	154692.00 Med Cost
4	Chemo Administration Charges for 6 cycle	1800 x 6 = 10800
5	Surgery (Other Major Surgery)	55000
6	Major OT - Service Charges	20000
7	Anesthesia Fee (Grade IV)	18000
8	HPE Report (Large Specimen)	3200
9	Supportive Care and Others Medicines	20000
10	CT Scan Whole Abdomen ,USG & Chest X – Ray MRI with Contrast 4 times	10,398 x 4= 41592
11	Complete Haemogram /CBC,Hb, RBC count & indicate,TLC DLC,Platelet,ESR,Peripheral smear Examination) KFT, LFT , BBVS	1850 x 12 = 22200
	TOTAL	385484.00

(Rupees Three Lakh Eighty Five Thousand Four Hundred Eighty Four Only)

The Estimate may be revised on the basis of treatment, complication or Disease progression. The cost and line of treatment may vary according to the condition of the patient from time to time, the intimation to this effect will be submitted to you accordingly.

Dr. Mritunjay Kumar
Medical Superintendent

Typed By : Rajesh Prasad
Curie-Abdur Razzaque Ansari
Cancer Institute
IRBA, RANCHI-835217
Irba, Ranchi - 835217 (Jharkhand)

Checked By : Arshad Nadeem



Medical Superintendent
Curie-Abdur Razzaque Ansari
Cancer Institute
IRBA, RANCHI-835217
Tel : 6206121942 • 0655885991
Fax : 6206121942 • 0655885991
Website : www.hcgel.com

• Tele Fax No. : 0651-6612120 • E-mail : hcgranchi@hcgel.com • website : www.hcgel.com

Excellence in Oncology Care & Research

सेवा में,

05/09/20

SMILE INDIA TRUST
SD A-21, SEC. 45
NOIDA, UP-201301

विषय:- कैंसर पीड़ित बच्ची को आर्थिक सहायता करने के
संदर्भ में !

महोदय,

सविनय निवेदन है कि मैं श्री प्रदीप भगत (खलखो), पिता-
स्व, जैगा भगत (खलखो), ग्राम - तिगरा, पोस्ट - ककशिया,
बाना - लापुंग, जिला - राँची झारखण्ड का निवासी हूँ।

मेरी पुत्री, सुश्री प्रिंसी खलखो, उम्र - 08 वर्ष, 2013 ई. सी.डी.
व्यूमर कैंसर (कमर में) से पीड़ित है। जिसका इलाज सी०
एम० सी० वेल्लोर में शुरू किया गया था, और अभी वर्तमान
में MCG Centre - Abdominal Rectum Cancer Institute,
MCG Ranchi में चल रहा है। अस्पताल प्रबंधन
के द्वारा इनके इलाज की अनुमानित खर्च बहुत ज्यादा
बताया गया है।

मेरी पुत्री सुश्री प्रिंसी खलखो केन्द्रीय विद्यालय, डीपा टोली,
राँची में अध्ययन कर रही हैं। अभी 02 नवम्बर पूरा की हैं। मैं
एक गरीब परिवार (BPL No 8583) का सदस्य हूँ। निजी
कार्य करके किसी प्रकार मैं अपने परिवार का भरण पोषण
कर रहा हूँ एवं अपनी पुत्री को पढ़ा भी रहा हूँ। इसलिए मैं
अपनी पुत्री की इलाज हेतु अनुमानित खर्च वहन करने में
असमर्थ हूँ।

अतः कृपया महोदय से विनम्रतापूर्वक निवेदन है कि मेरी
पुत्री के इलाज हेतु उचित आर्थिक सहायता प्रदान करने
की कृपा की जाए, जिससे मेरी पुत्री जल्द से जल्द स्वास्थ्य
लाभ को प्राप्त कर सके। इस उपकार हेतु मैं और मेरा
परिवार आजीवन आपकी कृतज्ञ बने रहेंगे।

आपका, इयाबिलाषी
प्रदीप भगत (खलखो)
श्री प्रदीप भगत (खलखो)
तिगरा, ककशिया
राँची।



Registration Id : REG-2020-KS/4326

Date of Collection : 22-Aug-2020

Patient Name : PRINCY KHALKHO

Date of Reporting : 22-Aug-2020

Referred by : DR. KUMAR SAURABH

Gender : Female

Age : 08 Y

Investigation Desired : COMPLETE BLOOD COUNT

Report

Investigation Name	Observed Value	Unit	Reference Range
COMPLETE BLOOD COUNT			
Haemoglobin	9.7	gms/dl	11.7-15.5
TOTAL WBC COUNT	6,300	cells/cumm	4100-11200
DIFFERENTIAL COUNT			
Neutrophils	52	%	39-74
Lymphocytes	36	%	19-51
Monocytes	07	%	4-12
Eosinophils	05	%	1-6
Basophils	00	%	0-2
RBC	4.56	/million	3.83-5.08
PCV (Hematocrit)	29.5	%	34.5-46.3
MCV	64.7	fl	80.4-95.9
MCH	22.0	Pg	27.2-33.5
MCHC	34.1	g/dl	32.5-35.2
Platelets Count	2.6	lakh	1.5-3.8

—End of Report—

DEEPAK
Verified By


Dr. Rajeev, MD
Consultant Pathologist


Dr. Soni Praveen Tripathi
Lab Director

Registration Id : REG-2020-KS/4326

Date of Collection : 22-Aug-2020

Patient Name : PRINCY KHALKHO

Date of Reporting : 22-Aug-2020

Referred by : DR. KUMAR SAURABH

Gender : Female

Age : 08 Y

Investigation Desired : LIVER FUNCTION TEST (Basic), KIDNEY FUNCTION TEST

Report

Investigation Name	Observed Value	Unit	Reference Range
LIVER FUNCTION TEST (Basic)			
BILIRUBIN TOTAL	0.4	mg/dl	0.3-1.2
BILIRUBIN DIRECT	0.2	mg/dl	< 0.2
BILIRUBIN INDIRECT	0.2	mg/dl	0.2-0.8
SGPT	31	U/L	15-50
SGOT	28	U/L	13-50
ALKALINE PHOSPHATASE	415	U/L	30-142
TOTAL PROTIEN	6.20	g/dl	5.7-8.0
ALBUMIN	3.84	g/dl	3.5-5.2
GLOBULIN	2.4	gm/dl	2.3-3.5
A/G RATIO	1.63		
KIDNEY FUNCTION TEST			
BLOOD UREA	27	mg/dl	10 - 45
SERUM CREATININE	0.3	mg/dl	0.6 -1.3
URIC ACID	4.1	mg/dl	3.5 - 7.2
SERUM SODIUM (Na+)	136	mmol/L	135 - 150
SERUM POTASSIUM (K+)	4.1	mmol/L	3.5 - 5.0

—End of Report—

DEEPAK
Verified By


Dr. Rajeev, MD
Consultant Pathologist


Dr. Soni Praveen Tripathi
Lab Director

Paediatric Haematology Oncology Unit
Child health Unit I
Christian Medical College and Hospital, Vellore

Name: Princy Kalko	H No: 409894F	D.O.B: 26/07/2011 (8 YR 7 MO)
Height: 119 cm	Weight: 19.3 kg	BSA: 0.81m ²

Diagnosis: High grade osteosarcoma with extensive cartilaginous (chondroblastic) differentiation, biopsy from left gluteal region- 2nd malignancy. Previously treated for RMS left gluteal region

Presentation: Child was a known case of ERMS left gluteal region localised disease. Treated with IVA chemotherapy+ wide local excision (margin +ve) + local RT. Completed treatment September 2013. Presented now in Jan 2020 with limping and swelling left hip region.

MRI limb (24/01/2020)

There is ill-defined marrow infiltrative heterogenous lesion of mixed signal intensity is seen in the entire left hemipelvic bones sparing the left inferior pubic ramus with following extensions Lesion measures 12.7 x 9.4x 10cm Imaging features are of aggressive malignancy arising from the left hemi-pelvic bones with trans-articular extension to the left sacroiliac joint, intra-articular extension to the left hip joint, suspicious skip lesion in the left femoral neck and encasement of the neurovascular bundle as detailed - highly suggestive of post radiation induced secondary osteosarcoma and requires biopsy correlation.

Biopsy No. 4057/20(29/01/2019): High grade osteosarcoma with extensive cartilaginous (chondroblastic) differentiation,

Bone scan (16/01/2020): Primary lesion in the left hemipelvis. No osseous metastasis.

CT Thorax (10/02/2020): no evidence of pulmonary metastasis

ECHO (11/02/2020): EF:61.4 % FS: 31.8%

Hearing Assessment: To be done

Name: Princy Kalko
Height: 119 cm

H No: 409894F
Weight: 19.3 kg

D.O.B: 26/07/2011(8 YR 7 MO)
BSA: 0.81m²

Diagnosis: High grade osteosarcoma with extensive cartilaginous (chondroblastic) differentiation, biopsy from left gluteal region- 2nd malignancy. Previously treated for RMS left gluteal region

MAP Chemotherapy: Cisplat-Dox chemotherapy -Day 1-3

Drugs: Cisplatin 60 mg /m² Day 1 & 2
Doxorubicin 25 mg /m² Day 1, 2, 3

Date	Drug	Dose	Administration details
Day 1			
T ₀ - T _{4h}	N/2 saline with 5% dext with KCl 10 mmol/500 ml	@ 100 ml/ hr	
T ₀	Doxorubicin	20 mg	in 100 ml NS over 4 hrs
T ₄	Mannitol 20 %	50 ml	over 1 hr
T ₅	Cisplatin	50 mg	in 100 ml NS over 4 hrs
Day 2			
T ₂₄	Doxorubicin	20 mg	in 100 ml NS over 4 hrs
T ₂₈	Mannitol 20 %	50 ml	over 1 hr
T ₂₉	Cisplatin	50mg	in 100 ml NS over 4 hrs
Day 3			
T ₄₈	Doxorubicin	20mg	in 100 ml NS over 4 hrs

Add 2 ml 50%MgSO₄. Alternate with 10ml Calcium gluconate to each pint of IVF
To continue hydration till 15 hours after the completion of Cisplatin.

Name: Princy Kalko
Height: 119 cm

H No: 409894F
Weight: 19.3 kg

D.O.B: 26/07/2011(8 YR 7 MO)
BSA: 0.81m²

Diagnosis: High grade osteosarcoma with extensive cartilaginous (chondroblastic) differentiation, biopsy from left gluteal region- 2nd malignancy. Previously treated for RMS left gluteal region

MAP chemotherapy – Day 22 & 29

Drug: Methotrexate 12 gm/m²
Folinic Acid 15mg/m² Q3H x 5 doses,
followed by Q6H till MTX level < 0.2

CBC, LFT, Creat should be checked a day prior to HD MTX

Time	Drug	Dose	Administration details
T-6	N/2 Saline+5%Dextrose+10 mmol/ltr KCl+ Sodabcarb	50mmol/L@ 100 ml/hr	To continue till MTX level <0.2 Check Urine pH

If Urine pH <7, increase NaHCO₃ to 75mmol/L and give 1 mmol/kg bolus over ½ hour.
Continue hydration Check Urine PH & electrolytes BD/TDS and creat OD

T0	Methotrexate	9 gm	in 500 ml N Saline over 3 hours
T24	Folinic Acid	12 mg	IV Q3H x 5 doses
T 39	Folinic Acid	12 mg	IV Q6H till MTX level < 0.2.

Dr.Deepthi Boddu

12/02/2020

Checked by Chemo Nurse :

Checked by Pharmacist:

Osteosarcoma – MAP chemotherapy- limb salvage surgery





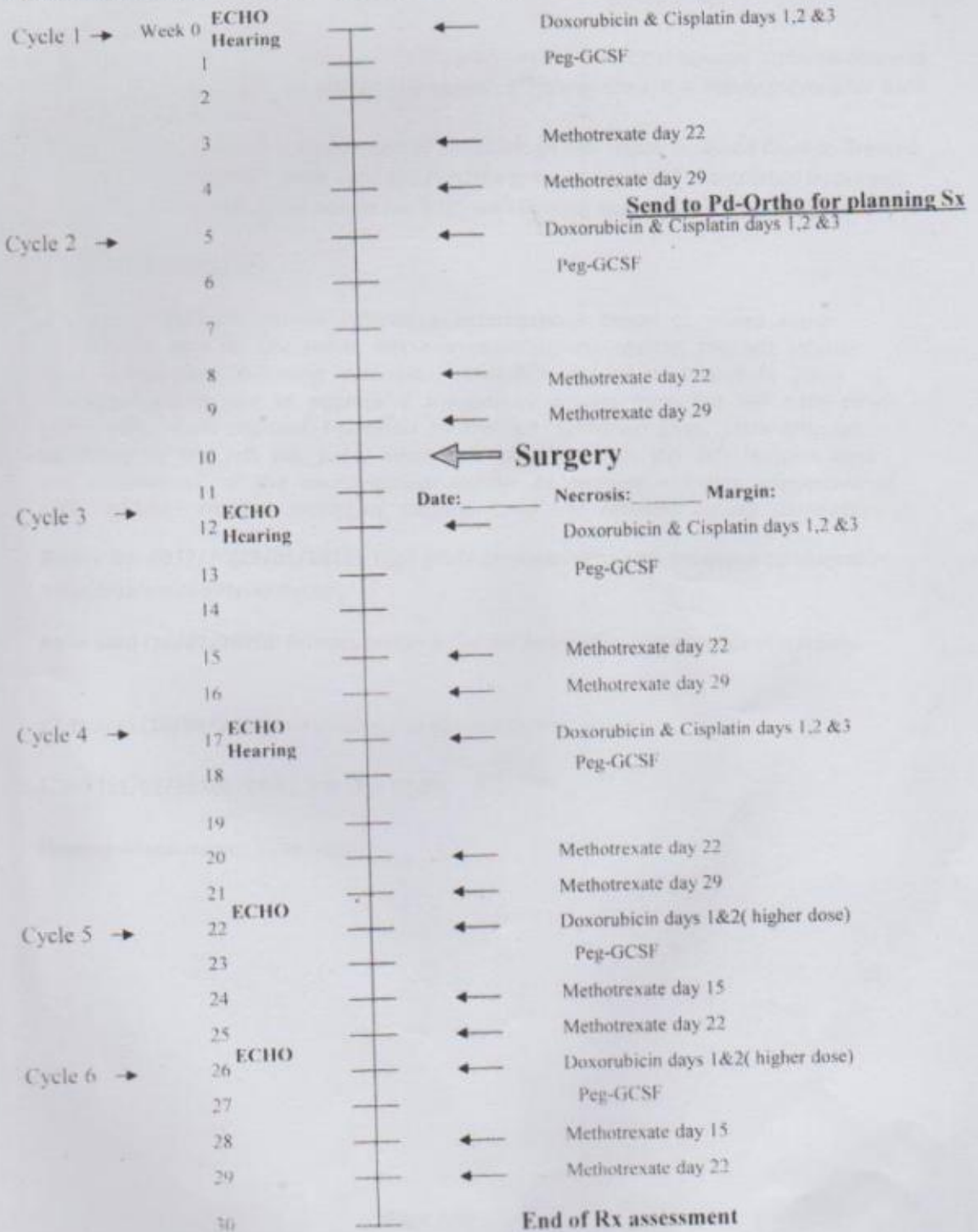

REDMI K20 PRO
AI TRIPLE CAMERA